AD

U. S. DEFENSE RESEARCH
OFFICE - LATIN AMERICA

ARMY ELEMENT



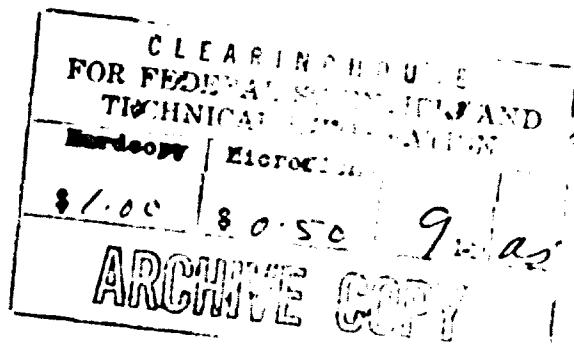

Research Report

Kidney and Liver Pathology in Human and Experimental Leptospirosis

ANNUAL REPORT

By: Dr. Thales de Brito

Army Proj. No. 2NO14501B71D 00 021 LA - Grant No. DA-ARO-49-092-65-G61

**Universidade de São Paulo, Instituto de Medicina Tropical
São Paulo, S. P., Brazil**

Rio de Janeiro, Brazil

**Office of the Chief, Research & Development, Department of the Army
Washington, D. C. 20310**

| D |

REPORT NUMBER 1

KIDNEY AND LIVER PATHOLOGY IN HUMAN AND EXPERIMENTAL
LEPTOSPIROSIS

ANNUAL REPORT

BY

T. de Brito
E. Freymiller
H.S. Santos
D.O. Penna
S. Soares de Almeida
P... Ayrosa Galvão

OCTOBER 1965

U.S. Army Element
Defense Research Office for Latin America
Rio de Janeiro, Brazil
DA-ARO-49- 092-65-C61

U.S. Department of the Army Project Number 2N01450LB71D 00 021 LA

Universidade de São Paulo
Instituto de Medicina Tropical
Escola Politécnica - Seção de Microscopia Eletrônica
Hospital "Emílio Ribas"
São Paulo - S.P. - Brazil

Distribution of This Document is Unlimited

1- SUMMARY - A light and electron microscopy of human and experimental leptospirosis of the guinea pig was done. The human study was carried out in kidney biopsies, but a liver biopsy study is now in progress. The experimental work, in guinea pigs, was done both in the kidney and liver and histochemical techniques were also performed.

The earliest lesion found was at the cell membrane, with partial or total disappearance of the brush border of the cells of the proximal tubuli as well as partial disappearance and distortion of the microvilli of the hepatic cells. Intercellular spaces were found to be enlarged both in the liver and kidney. Capillaries of the experimental animal showed endothelial cell tumefaction and, sometimes, disjunction of the endothelial lining, a finding also in accordance with the basic pathology of the disease. Mitochondrial pathology, seen in humans, was seen in the experimental animal only at the late phase of the disease. However, a definite increase of so called "dense bodies", whose origin was discussed, was seen in both cases. Also described, a mild but definite focal glomerular lesion, which provides anatomical basis for the proteinuria seen in the disease.

The above described pathology is in accordance with the possibility of a toxin as the main mechanism acting in leptospiral pathogenicity.

2- FOREWORD - Previous work has shown that it is possible to safely perform kidney and liver (1,3,7,9) biopsies in patients with leptospirosis, provided that a maximum of care be taken to avoid complications. New possibilities in the study of the basic lesions of the disease were opened, and techniques like the histochemical ones and those using the electron microscope could now be used.

In order to better understand the disease in humans a re-evaluation of the experimental disease was in order.

In conducting the research described in this report, the investigators adhered to the Principles of Laboratory Animal Care as established by the National Society for Medical Research.

3- BODY OF REPORT - The study of the human disease has been continued and a first paper has been delivered recently (1). So far we have performed 21 kidney biopsies in leptospirotic patients without complications. The light microscopy study of these biopsies showed that the lesions were less marked but essentially similar to the ones seen in autopsy.

The electron microscopy study was done in six patients, all of them, with the exception of a 12 year-old boy, being male adults, ranging in age from 20 to 41 years. The biopsies were performed at different stages of the illness but they were always postponed until the grossly hemorrhagic phase of the disease had been superseded.

Slices 0.3-0.5 mm thick were cut with a razor blade knife from three different levels of the fragments and fixed 1.5 to 2 hours at 5°C in 1 per cent osmium tetroxide buffered to pH 7.3 with veronal acetate buffer (PVALDE). After being dehydrated in a graded series of ascending alcohols, tissues were embedded either in methacrylate or in Epon 812. Thin sections were cut on a Porter-Blum microtome equipped with glass knives. The sections were doubly stained, first in uranyl acq

tate and then in lead citrate. The preparations were examined in a Siemens Elmiskop I electron microscope with a 50° objective aperture and operating at 80 kv.

This electron microscopy study disclosed a definite glomerular lesion in human leptospirosis, characterized by focal thickening of the basal membrane and fusion of the foot process of the glomerular epithelial cell. This is in agreement with the proteinuria seen in the disease. Worth while mentioning that previous light microscopy studies by HOPPISCH and BOND (5) had also pointed out to a glomerular lesion in human leptospirosis.

However, tubular pathology was more prominent than the glomerular lesions and was characterized by a total or partial brush border loss, a finding in agreement with the poor P.S stain of the proximal tubules border seen in light microscopy. The tubular cells showed frequent dense bodies in their cytoplasm, about the size and shape of the mitochondria. As a matter of fact few of them had romanescence distorted cristae which was in agreement with a first interpretation, that is, that they were altered mitochondria. However, in the discussion it cannot be left out the possibility that they could be lysosomes and even protein droplets inside digestive vacuoles of the cell. This idea is in accordance with the proteinuria seen in the disease.

A mitochondrial pathology was seen by us in our light microscopy study (9) and confirmed in this electron microscopy approach. There were tubular cells with a definite mitochondrial depletion. However no structural alteration of these organelles were seen, unless we interpreted some of the previously described dense bodies as altered mitochondria.

Another finding was a partial disjunction of the cellular limits between adjacent tubular cells, giving rise to an enlarged intercellular space. This cellular disjunction, among other factors, could contribute to the tubular failure through a shunt mechanism between glomerular filtrate and the kidney interstitium. However, it is necessary to mention that the junctional complexes of the epithelial cells appeared preserved. If this interpretation is correct we must postulate an increased functional permeability of those complexes which usually act as a "seal" of the intercellular space. Another interpretation is that the enlargement of the intercellular spaces is due to interstitial edema fluid which, originating from altered vessels went through the basal tubular membrane and is now dissociating the epithelial cells. Capillary pathology was poor in the human disease.

Liver biopsies are available to us, obtained through a microlaparotomy, a technique used by MONT.NS (6) and which appears to be a safe procedure in human leptospirosis. However, before further studying the human liver using histochemical and electron microscopy procedures a reevaluation of the experimental disease with similar techniques was in order.

An experiment was carried out using forty-three guinea-pigs, most of them weighing an average of 421 g. Five experiments were performed. The strains of Leptospira icterohaemorrhagiae used were originally isolated from rats and cultivated from fragments of liver and kidney in Fletcher's medium for 8 to 10 days at 28°C. Virulence was

enhanced through an initial inoculum of 0.5 ml of culture into the peritoneum of healthy guinea pigs weighing an average of 250 g. At the terminal phase of the disease these animals were killed with a blow in the head and 1:5 liver-kidney homogenates in saline were prepared. About 1 ml of the suspension was administered intraperitoneally in the animals used in the experiment. Animals were sacrificed in a initial phase of the disease, usually around 3-4 days after the inoculum and in a terminal phase of the disease, usually around the 5-7 th day of illness. Two healthy guinea pigs were similarly manipulated for each experiment.

Necropsy was performed immediately after death and besides a light microscopy study of liver and kidney fragments a histochemical study was also carried out. Fragments of liver and kidney were cut 7 micra thick in a cryostat microtome either without or with 24 hours fixation at 5°C in 4% formalin, pH 7.2, plus 7.5% of sucrose. The fixed fragments before cutting were transferred to a mixture of sucrose and gum acacia for 24-48 hours at 5°C. Succinate dehydrogenase activity using as substrate the Nitro B.T (ditetrazolium chloride) and the M.T.T. [3-(4,5-dimethylthiazolil-2)-2,5-diphenyl tetrazolium bromide] was studied according to techniques described by PERSE (8) in the non fixed fragments. Also studied in the non fixed fragments but only in two experiments was the cytochrome oxidase activity using as substrate the paraaminodiphenylamine, according to technique of EURSTONE (2). In the fixed fragments alkaline phosphatase (using as substrates either Gomori's medium or sodium -naphthyl phosphate), acid phosphatase (HOLT's technique, 4) and nonspecific esterase (using as substrate the sodium -naphthyl acetate) were studied. In 10 animals electron microscopy was also carried out in a way similar to that used for humans except that the inclusion was only in EPON 812.

The light microscopy study showed findings which are in agreement with previous descriptions. Histochimistry revealed that only the alkaline phosphatase activity, demonstrated only in the kidney tubules, correlated well with the degree of the kidney lesion. At the early phase of the disease its activity was seen to disappear from groups of nephrons and, at the late phase large areas of enzyme activity depletion was observed. The P.S positive zone of the proximal tubules also disappeared in most of the proximal tubuli at the late phase of the disease. These findings correlate well with the electron microscopy data which showed brush border alteration similar to that seen in humans. Also seen, the cellular disjunction with the appearance of enlarged intercellular spaces and the preservation of the junctional complexes.

The respiratory enzymes, acid phosphatase and nonspecific esterase did not show prominent alteration. However, these findings must be taken carefully because only a qualitative and not a quantitative study was carried out in this experiment.

Liver cells also showed a depletion and/or an alteration of the microvilli at the late phase of the disease. Biliary ductules also revealed altered microvilli. Intercellular spaces appeared enlarged and, in few cases, disappearance of junctional complexes was seen. This is particularly evident in cases where the light microscopy study showed the lack of normal trabeculation of the hepatic cells, a finding described in human autopsy examinations (5).

Regarding the hepatic and tubular cells as a whole, an increase in number of so-called "dense bodies" was seen with a morphological aspect similar to the ones described in humans. Besides the previous interpretations regarding their origin, the ones located in hepatic cells could be regarded as lipofuscin granules.

Glomerular pathology was less evident than that of human cases. However, in few animals killed at the late phase of the disease a basal membrane thickening and focal foot process fusion of the epithelial cells was observed.

Mitochondrial pathology was seen in only few cases and at the late phase of the disease. It was characterized by mitochondrial depletion and swollen mitochondria with altered cristae.

Capillaries of the kidney interstitium showed swollen endothelial cells and, sometimes, areas of disjunction between cells. Kupffer's cells appeared enlarged with many "dense bodies" in their cytoplasm which could be interpreted as engulfed debris.

Leptospira were seen in this experimental study, both in the liver and kidney, made up by a central axis with spirae around it. They were located between liver cells, in the tubular and in the liver sinusoidal lumina.

Both the human and the experimental data show that the earliest lesion of leptospirosis is at the cell membrane. Although L. icterohaemorrhagiae has not been conclusively demonstrated to possess a toxin, the clinical, histological and cytological evidences suggests a toxin as the mechanism of leptospiral pathogenicity. Our work is in accordance with a circulating toxin which, in the liver of the experimental animal would produce microvilli distortion and disappearance, interfering with the normal exchanges between the cell and the blood. Both in the kidney of humans and experimental animals this so far hypothetical toxin action would be mild in the glomerulus and more definite in the tubuli, chiefly proximal tubules, where it produces the brush border pathology through an enhanced action due to their concentration power. The enlarged intercellular spaces and the capillary lesions of the experimental animal could also be explained by a similar toxin action. Only at the late phase of the disease that other organelles would deteriorate in a such way that in the more severe cases cellular necrosis supervenes.

The above findings are in accordance with a low level of serum transaminase seen in the disease. More difficult to explain is the high level of mucoproteins unless we could admit that they were mainly located at the cell membrane, being then liberated through the toxin action.

No conclusive explanation for the mechanism of the icterus in leptospirosis was found. The lesions in the biliary ductules are incpecific and found both in intra-hepatic and extra-hepatic forms of cholestasis. On the other hand, hepatic cell disjunction might provide a short cut between biliary ductules and liver sinusoidal lining. However, studies of the biopsied liver in human leptospirosis, now in progress, are showing marked icterus with similar lesions regarding the biliary ductules microvilli but without an accentuated disjunction of the liver cells. It is possible that the icterus had a genesis si-

milar to that seen in other forms of cholestasis, like the one produced by chlorpromazin.

BIBLIOGRAPHY

- 1- BRITO, T.; PENNA, D.O.; SANTOS, H.S.; FREYMÜLLER, E.; SOARES DE ALMEIDA, S.; AYROSA GALVÃO, P.A. & PEREIRA, V. - Electron microscopy of human leptospirosis (kidney biopsies). Amer. J. Trop. Med., 14: 397-403, 1965.
- 2- BURSTONE, M.S. - Enzyme histochemistry and its application in the study of neoplasms. New York, Academic Press, 1962.
- 3- DOTTI, F. & SABBIONI, G. - Il quadro istomorfologico del fegato nelle leptospirose benigne: studio bioptico con particolare riguardo alle forme anicteriche. Arch. Pat. Clin. Med., 36: 81-101, 1959.
- 4- HOLT, S.J. & HICKS, R.M. - The localization of acid phosphatase in rat liver cells as revealed by combined cytochemical staining and electron microscopy. J. Biophys. Biochem. Cytol., 11: 47-66, 1961.
- 5- KOPPISCH, E. & BOND, W.H. - The morbid anatomy of human leptospirosis: a report of thirteen fatal cases. Symposium on Leptospirosis (11-12 December, 1952), Medical Science Publication N° 1. Washington, U.S. Govt. Printing Office, 1952. pg. 23-105.
- 6- MONTANS, D. - Unpublished data.
- 7- OSTERTAG, H. - Leptospirosis ictiohaemorrhagica in Bulgarien. Ztschr. Hyg., 131: 482-500, 1950.
- 8- PEARSE, A.G.E. - Histochemistry: theoretical and applied. Second edition. London, J.&A. Churchill, 1961.
- 9- PENNA, D.O.; BRITO, T.; AGUIAR PUPO, A.; MARCONDES MACHADO, M.; AYROSA GALVÃO, P.A. & ALMEIDA, S.S. - Kidney biopsy in human leptospirosis. Amer. J. Trop. Med., 12: 896-901, 1963.

Unclassified

Security Classification

DOCUMENT CONTROL DATA - R&D

(Security classification of title, body of abstract and indexing annotation must be entered when the overall report is classified)

1 ORIGINATING ACTIVITY (Corporate author) Instituto de Medicina Tropical Universidade de São Paulo	2a REPORT SECURITY CLASSIFICATION Unclassified
	2b GROUP N/A

3. REPORT TITLE

Kidney and Liver Pathology in Human and Experimental Leptospirosis.

4 DESCRIPTIVE NOTES (Type of report and inclusive dates)

Annual Report, 15 Oct 64 - 15 Oct 65.

5 AUTHOR(S) (Last name, first name, initial)

de Brito, Thales

6. REPORT DATE

Oct 65

7a TOTAL NO OF PAGES

5

7b NO OF REFS

9

8a CONTRACT OR GRANT NO.

DA-ARO-49-092-65-061

b. PROJECT NO

2N014501B71D

c.

d.

9a ORIGINATOR'S REPORT NUMBER(S)

Annual Report No. 1

9b OTHER REPORT NO(S) (Any other numbers that may be assigned this report)

10 AVAILABILITY/LIMITATION NOTICES

Unlimited

11 SUPPLEMENTARY NOTES

12 SPONSORING MILITARY ACTIVITY

U.S. Army Element
Defense Research Office for
Latin America

13 ABSTRACT A light and electron microscopy of human and experimental leptospirosis of the guinea pig was done. The human study was carried out in kidney biopsies, but a liver biopsy study is now in progress. The experimental work, in guinea pigs, was done both in the kidney and liver and histochemical techniques were also performed. The earliest lesion found was at the cell membrane, with partial or total disappearance of the brush border of the cells of the proximal tubuli as well as partial disappearance and distortion of the microvilli of the hepatic cells. Intercellular spaces were found to be enlarged both in the liver and kidney. Capillaries of the experimental animal showed endothelial cell tumefaction and, sometimes, disjunction of the endothelial lining, a finding also in accordance with the basic pathology of the disease. Mitochondrial pathology, seen in humans, was seen in the experimental animal only at the late phase of the disease. However, a definite increase of so called "dense bodies," whose origin was discussed, was seen in both cases. Also described, a mild but definite focal glomerular lesion, which provides anatomical basis for the proteinuria seen in the disease. The above described pathology is in accordance with the possibility of a toxin as the main mechanism acting in leptospiral pathogenicity.

Unclassified
Security Classification

KEY WORDS	LINK A		LINK B		LINK C	
	ROLE	WT	ROLE	WT	ROLE	WT
Pathology Leptospirosis Electronmicroscopy Kidney Biopsy Liver Biopsy Parasites Histochemistry Pathogenesis						
INSTRUCTIONS						
<p>1. ORIGINATING ACTIVITY: Enter the name and address of the contractor, subcontractor, grantee, Department of Defense activity or other organization (corporate author) issuing the report.</p> <p>2a. REPORT SECURITY CLASSIFICATION: Enter the overall security classification of the report. Indicate whether "Restricted Data" is included. Marking is to be in accordance with appropriate security regulations.</p> <p>2b. GROUP: Automatic downgrading is specified in DoD Directive 5200.10 and Armed Forces Industrial Manual. Enter the group number. Also, when applicable, show that optional markings have been used for Group 3 and Group 4 as authorized.</p> <p>3. REPORT TITLE: Enter the complete report title in all capital letters. Titles in all cases should be unclassified. If a meaningful title cannot be selected without classification, show title classification in all capitals in parenthesis immediately following the title.</p> <p>4. DESCRIPTIVE NOTES: If appropriate, enter the type of report, e.g., interim, progress, summary, annual, or final. Give the inclusive dates when a specific reporting period is covered.</p> <p>5. AUTHOR(S): Enter the name(s) of author(s) as shown on or in the report. Enter last name, first name, middle initial. If military, show rank and branch of service. The name of the principal author is an absolute minimum requirement.</p> <p>6. REPORT DATE: Enter the date of the report as day, month, year, or month, year. If more than one date appears on the report, use date of publication.</p> <p>7a. TOTAL NUMBER OF PAGES: The total page count should follow normal pagination procedures, i.e., enter the number of pages containing information.</p> <p>7b. NUMBER OF REFERENCES: Enter the total number of references cited in the report.</p> <p>8a. CONTRACT OR GRANT NUMBER: If appropriate, enter the applicable number of the contract or grant under which the report was written.</p> <p>8b. & 8d. PROJECT NUMBER: Enter the appropriate military department identification, such as project number, subproject number, system numbers, task number, etc.</p> <p>9a. ORIGINATOR'S REPORT NUMBER(S): Enter the official report number by which the document will be identified and controlled by the originating activity. This number must be unique to this report.</p> <p>9b. OTHER REPORT NUMBER(S): If the report has been assigned any other report numbers (either by the originator or by the sponsor), also enter this number(s).</p> <p>10. AVAILABILITY/LIMITATION NOTICES: Enter any limitations on further dissemination of the report, other than those imposed by security classification, using standard statements such as:</p> <ul style="list-style-type: none"> (1) "Qualified requesters may obtain copies of this report from DDC." (2) "Foreign announcement and dissemination of this report by DDC is not authorized." (3) "U. S. Government agencies may obtain copies of this report directly from DDC. Other qualified DDC users shall request through _____." (4) "U. S. military agencies may obtain copies of this report directly from DDC. Other qualified users shall request through _____." (5) "All distribution of this report is controlled. Qualified DDC users shall request through _____." <p>If the report has been furnished to the Office of Technical Services, Department of Commerce, for sale to the public, indicate this fact and enter the price, if known.</p> <p>11. SUPPLEMENTARY NOTES: Use for additional explanatory notes.</p> <p>12. SPONSORING MILITARY ACTIVITY: Enter the name of the departmental project office or laboratory sponsoring (paying for) the research and development. Include address.</p> <p>13. ABSTRACT: Enter an abstract giving a brief and factual summary of the document indicative of the report, even though it may also appear elsewhere in the body of the technical report. If additional space is required, a continuation sheet shall be attached.</p> <p>It is highly desirable that the abstract of classified reports be unclassified. Each paragraph of the abstract shall end with an indication of the military security classification of the information in the paragraph, represented as (TS), (S), (C), or (U).</p> <p>There is no limitation on the length of the abstract. However, the suggested length is from 150 to 225 words.</p> <p>14. KEY WORDS: Key words are technically meaningful terms or short phrases that characterize a report and may be used as index entries for cataloging the report. Key words must be selected so that no security classification is required. Identifiers, such as equipment model designation, trade name, military project code name, geographic location, may be used as key words but will be followed by an indication of technical context. The assignment of links, rules, and weights is optional.</p>						